

## Important error or diagnosis being tested: Ability to identify errors to a dental impression



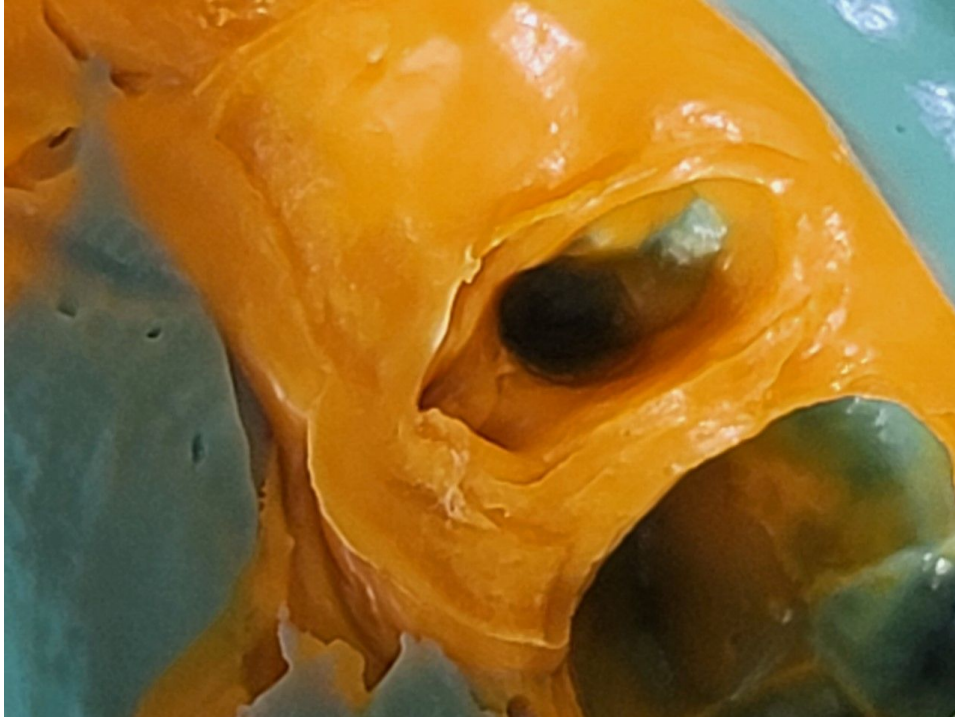

1. Is the void on the facial surface of #4 clinically acceptable?
  - a. Yes
  - b. No
  
2. What are the next steps that should be taken after this impression?
  - a. A new impression should be taken
  - b. Reline the current impression with PVS.
  - c. Impression is acceptable no need to do anything else

**Sepideh Shaffer, D.D.S.**

*Clinical Assistant Professor of Dental Medicine*

**TOURO COLLEGE OF DENTAL MEDICINE**



**Touro College of Dental Medicine**  
AT NEW YORK MEDICAL COLLEGE