

A periodontal examination reveals a 7 mm pocket on the distal of #15. Which of the following should be performed next?



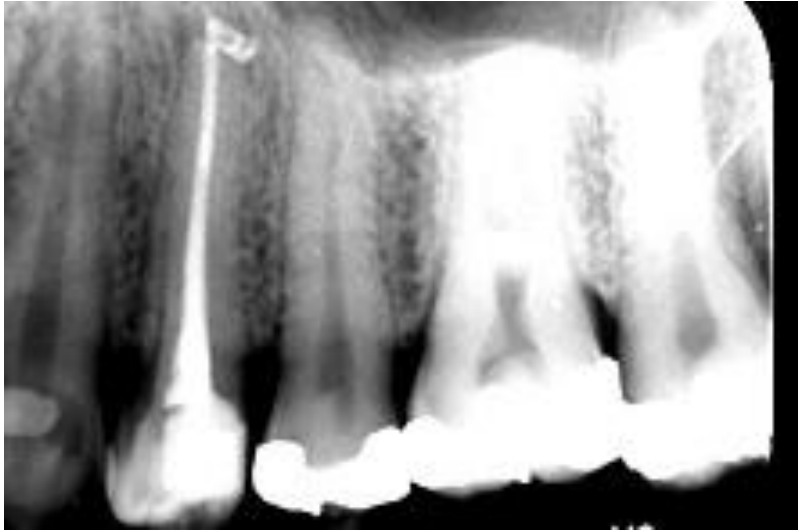

- a bitewing radiograph
- a periapical radiograph of tooth #15
- a panoramic radiograph
- scaling and root planning
- extraction of #15

Pollene Speed McIntyre, MS. DDS. FACD.  
Clinical Assistant Professor  
Co-Director, Operative Clerkship  
Department of Restorative Dentistry  
University of Washington School of Dentistry

